

**PennHIP Report**

Referring Veterinarian: Dr Adrienne Robertson Email: admin@bannonwoodsvet.com	Clinic Name: Bannon Woods Veterinary Clinic Clinic Address: 11116 Dezern Ave Fairdale, KY 40118 Phone: (502) 363-6304 Fax:(502) 363-6336
--	--

**Patient Information**

Client: Jackson, Kalee Patient Name: Lavender Reg. Name: Jackson's Lavender Galaxy PennHIP Num: 130485 Species: Canine Date of Birth: 06 Mar 2018 Sex: Female Date of Study: 23 May 2019 Date of Report: 26 May 2019	Tattoo Num: Patient ID: 28274 Registration Num: WS60142211 Microchip Num: 991001001925714 Breed: DOBERMAN PINSCHER Age: 14 months Weight: 66.6 lbs/30.2 kgs Date Submitted: 23 May 2019
--	--

**Findings**

Distraction Index (DI): Right DI = 0.27, Left DI = 0.27.  
 Osteoarthritis (OA): **No radiographic evidence of OA for either hip.**  
 Cavitation/Other Findings: No cavitation present.

**Interpretation**

Distraction Index (DI): The laxity ranking is based on the hip with the greater laxity (larger DI). In this case the DI used is 0.27.  
 OA Risk Category: The DI is less than or equal to 0.30. This patient is at minimal risk for hip OA.  
 Distraction Index Chart:



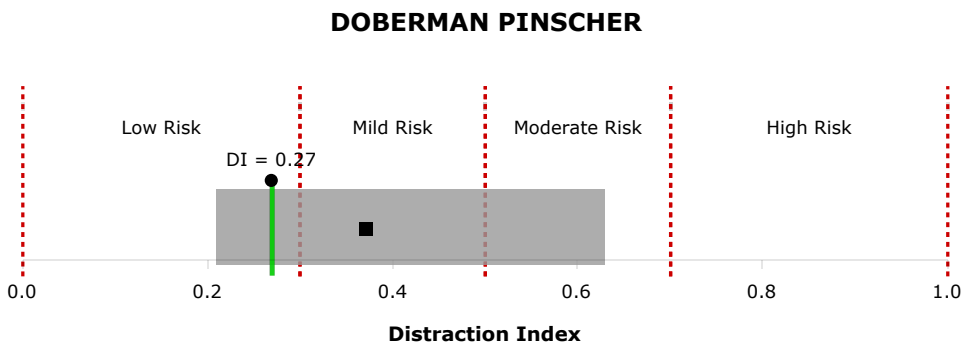

**BREED STATISTICS:** This interpretation is based on a cross-section of 649 canine patients of the DOBERMAN PINSCHER breed in the AIS PennHIP database. The gray strip represents the central 90% range of DIs (0.21 - 0.63) for the breed. The breed average DI is 0.37 (solid square). The patient DI is the solid circle (0.27).

**SUMMARY:** The degree of laxity (DI = 0.27) falls within the central 90% range of DIs for the breed. This amount of hip laxity places hip at a minimal risk to develop hip OA. **No radiographic evidence of OA for either hip.**